



Imaging and clinical features of patients with 2019 novel coronavirus SARS-CoV-2

Xi Xu¹ · Chengcheng Yu² · Jing Qu² · Lieguang Zhang² · Songfeng Jiang² · Deyang Huang² · Bihua Chen² · Zhiping Zhang² · Wanhua Guan² · Zhoukun Ling² · Rui Jiang² · Tianli Hu² · Yan Ding² · Lin Lin² · Qingxin Gan² · Liangping Luo¹ · Xiaoping Tang² · Jinxin Liu²

Received: 10 February 2020 / Accepted: 19 February 2020
© Springer-Verlag GmbH Germany, part of Springer Nature 2020

Abstract

Background The pneumonia caused by the 2019 novel coronavirus (SARS-CoV-2, also called 2019-nCoV) recently break out in Wuhan, China, and was named as COVID-19. With the spread of the disease, similar cases have also been confirmed in other regions of China. We aimed to report the imaging and clinical characteristics of these patients infected with SARS-CoV-2 in Guangzhou, China.

Methods All patients with laboratory-identified SARS-CoV-2 infection by real-time polymerase chain reaction (PCR) were collected between January 23, 2020, and February 4, 2020, in a designated hospital (Guangzhou Eighth People's Hospital). This analysis included 90 patients (39 men and 51 women; median age, 50 years (age range, 18–86 years). All the included SARS-CoV-2-infected patients underwent non-contrast enhanced chest computed tomography (CT). We analyzed the clinical characteristics of the patients, as well as the distribution characteristics, pattern, morphology, and accompanying manifestations of lung lesions. In addition, after 1–6 days (mean 3.5 days), follow-up chest CT images were evaluated to assess radiological evolution.

Findings The majority of infected patients had a history of exposure in Wuhan or to infected patients and mostly presented with fever and cough. More than half of the patients presented bilateral, multifocal lung lesions, with peripheral distribution, and 53 (59%) patients had more than two lobes involved. Of all included patients, COVID-19 pneumonia presented with ground glass opacities in 65 (72%), consolidation in 12 (13%), crazy paving pattern in 11 (12%), interlobular thickening in 33 (37%), adjacent pleura thickening in 50 (56%), and linear opacities combined in 55 (61%). Pleural effusion, pericardial effusion, and lymphadenopathy were uncommon findings. In addition, baseline chest CT did not show any abnormalities in 21 patients (23%), but 3 patients presented bilateral ground glass opacities on the second CT after 3–4 days.

Conclusion SARS-CoV-2 infection can be confirmed based on the patient's history, clinical manifestations, imaging characteristics, and laboratory tests. Chest CT examination plays an important role in the initial diagnosis of the novel coronavirus pneumonia. Multiple patchy ground glass opacities in bilateral multiple lobular with periphery distribution are typical chest CT imaging features of the COVID-19 pneumonia.

Keywords 2019 novel coronavirus pneumonia · COVID-19 · SARS-CoV-2 · Infection · Imaging features · Computed tomography · Ground glass opacification

Xi Xu and Chengcheng Yu contributed equally to this work.

This article is part of the Topical Collection on Infection and inflammation

Please note that due to the time-sensitive nature of the work presented in this article, standard peer-review has been bypassed to ensure rapid publication. The article has been directly assessed by the Editor-in-Chief.

✉ Liangping Luo
luolp@jnu.edu.cn

✉ Xiaoping Tang
xtang@21cn.com

✉ Jinxin Liu
Liujsx83710378@126.com

¹ Department of Medical Imaging Center, The First Affiliated Hospital, Jinan University, No. 613, Huangpu Road West, Tianhe District, Guangzhou 510630, Guangdong Province, China

² Department of Radiology, Guangzhou Eighth People's Hospital, Guangzhou Medical University, No. 8, Huaying Road, Baiyun District, Guangzhou 510060, Guangdong Province, China

Introduction

In December 2019, a series of pneumonia caused by the 2019 novel coronavirus (SARS-CoV-2) break out in Wuhan, Hubei, China. Since then, the COVID-19 confirmed cases are increasing rapidly. As of February 10, 2020, a total of 40,265 confirmed cases have been reported in China, with another 23,589 suspected cases, 909 fatal cases, and 3501 discharged patients. Moreover, more than 300 similar cases have been identified in other 24 countries. On December 30, 2019, WHO announced the event constituted a Public Health Emergency of International Concern (PHEIC), indicating that a big threat to global health has been posed by the novel coronavirus infections.

SARS-CoV-2 is a betacoronavirus that belongs to the family Coronaviridae and the order Nidovirales [1]. Up to date, six coronavirus species have been identified to infect humans and cause disease. Among them, 229E, OC43, NL63, and HKU1 infections are frequently mild, mostly caused common cold symptoms [2]. The other two species, severe acute respiratory syndrome coronavirus (SARS-CoV) and Middle East respiratory syndrome coronavirus (MERS-CoV), might cause fatal illness [3]. SARS-CoV-2 is the seventh member of the coronaviruses that infects humans [4]. Infected patients predominantly presented with fever, cough, and radiological ground glass lung opacities, which resemble SARS-CoV and MERS-CoV infections [5].

A recent publication reported a familial cluster of pneumonia linked to SARS-CoV-2, which indicated the human transmission of the disease [6]. In this family, a 10-year-old child had ground glass lung opacification, but no clinical symptoms. The patient was confirmed to be affected by this novel coronavirus by real-time polymerase chain reaction (PCR). These findings indicate that some patients with SARS-CoV-2 infection are asymptomatic. If some people have a clear history of exposure, regardless of clinical symptoms, or if they present suggestive clinical manifestations, regardless of

history of exposure, it is necessary to confirm whether they are infected by chest CT or SARS-CoV-2 nucleic acid tests.

Chest CT plays an important role in timely detecting lung abnormalities, allowing for early treatment. We aimed at describing clinical and CT imaging characteristics of 90 patients with SARS-CoV-2 infection and early follow-up appearances of 52 patients. We hope our findings will provide useful information for medical imagers to recognize the COVID-19 pneumonia and assess its evolution.

Materials and methods

Patients

The study was conducted in accordance with the principles of the Declaration of Helsinki. Our institutional review board waived written informed consent for this retrospective study that evaluated de-identified data involving no potential risk to patients and no link between the patients and the researchers. All patients with laboratory-identified SARS-CoV-2 infection by real-time PCR were collected between January 23, 2020, and February 4, 2020. The clinical data analyzed were as follows: age, sex, exposure history, comorbid conditions, symptoms, and laboratory results.

Image acquisition and analysis

All included patients underwent baseline chest non-contrast enhanced CT in a designated hospital (Guangzhou Eighth People's Hospital). An Optima CT680 scanner (GE Medical Systems, Milwaukee, WI) was used and set at 210 mA and 120 kV, with the minimum slice thickness of 1 mm. All images were analyzed by two senior chest radiologists with 15–20 years of experience, in a consistent manner. Image analysis, focused on the lesion features of each patient, included (a) distribution characteristics, (b) number of lobes involved, (c) lobe of lesion distribution, (d)

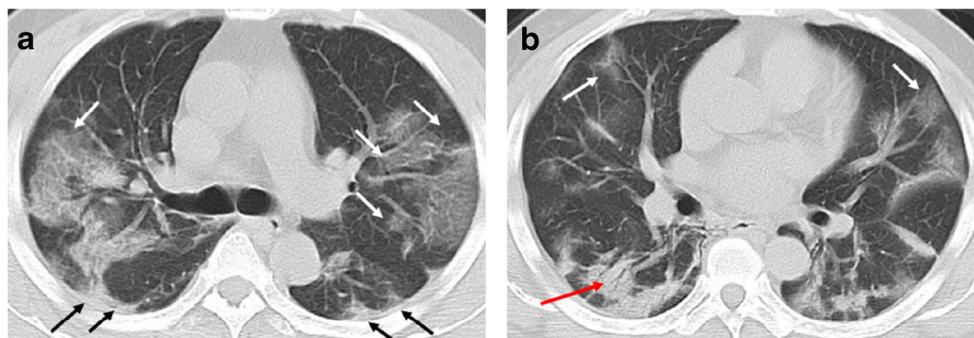

Fig. 1 A 49-year-old man with history of recent travel to Wuhan presented with fever and cough for 6 days. **a, b** Non-contrast enhanced chest CT showed multiple peripheral patchy ground glass opacities in bilateral multiple lobular and subsegmental with obscure boundary (white arrows),

as well as thickening of the adjacent pleura (black arrows). Besides, CT scan also demonstrated consolidation in the right lower lobe and air bronchogram sign in the lesion (red arrow)

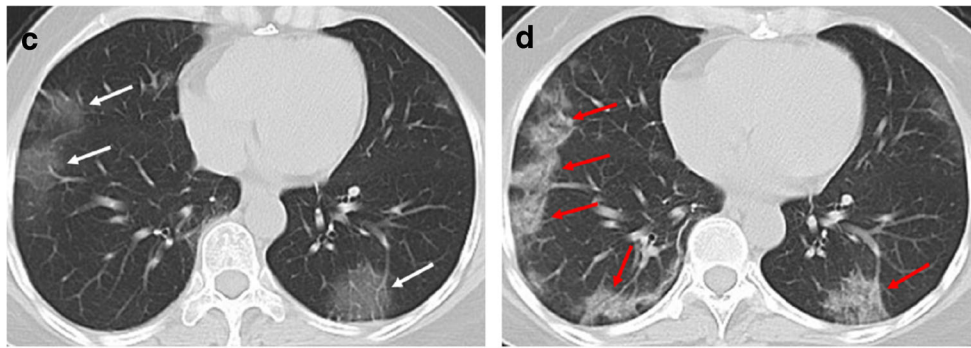

Fig. 2 A 49-year-old woman with history of recent travel to Wuhan, presented with fever and cough for 8 days. **a** Non-contrast enhanced chest CT demonstrated multiple ground glass opacification in the both lower

lobes (white arrows). **b** After 4 days, the follow-up CT scan showed enlarged lesions and increased density of the lesions compared with previous images, indicating disease progression (red arrows)

patterns of the lesion (e.g., ground glass opacification, consolidation, cavitation, crazy paving pattern), (e) other signs in the lesion (e.g., interlobular septal thickening, air bronchogram sign), and (f) other findings (e.g., adjacent pleura thickening, pleural effusion, pericardial effusion, thoracic lymphadenopathy, pulmonary emphysema). Thoracic lymphadenopathy was defined as lymph node size of ≥ 10 mm in short-axis; ground glass opacification was defined as hazy opacity that did not obscure underlying bronchial and vascular margins (Figs. 1 and 2); consolidation was defined as opacification with obscuration of bronchial structures and pulmonary vessels [7]; crazy paving pattern was defined as ground glass opacification with associated interlobular septal thickening [8] (Fig. 3). The alterations caused by underlying lung diseases (such as tuberculosis, lung cancer) were not included in this study.

Fifty-two patients underwent a second chest CT after 1–6 days (mean 3.5 days). These images were evaluated for lesions' evolution by two senior radiologists, in a consistent manner. Changes in lung lesions were divided as no change, disease resolution, and disease progression.

Results

This study included 90 patients (39 men and 51 women; median age, 50 years (age range, 18–86 years). Table 1 summarizes patients' clinical characteristics. Most patients had a

history of exposure in Wuhan or to infected patients; exposure history was unknown in 4 (4%) patients. The majority of patients presented with fever and cough. Six (7%) patients were asymptomatic. Half of the patients hold comorbidities. Thirty-eight (42%) patients showed elevated C-reactive protein. Patients with decreased white blood cells were more than those with increased white blood cells.

Baseline chest CT showed abnormalities in 69 patients, and 53 (59%) patients had more than two lobes involved. More than half of the patients presented bilateral, multifocal lung lesions, with peripheral distribution. Lesions were inclined to distribute in the lower lobes. Of the 90 patients included, 65 (72%) had ground glass opacification, 12 (13%) had consolidation, and 11 (12%) patients presented with crazy paving pattern. Thirty-three (37%) patients had interlobular thickening, 55 (61%) had combined linear opacities, 7 (8%) showed air bronchogram sign, and 50 (56%) presented adjacent pleura thickening. Pleural effusion, pericardial effusion, cavitation, thoracic lymphadenopathy, and pulmonary emphysema were uncommon imaging findings in these patients (Table 2).

Fifty-two patients repeated a chest CT examination after 1–6 days. Among them, 10 patients (19%) had no changes, 4 patients (8%) had disease resolution, and 38 patients (73%) had disease progression (Table 3). In 3 patients (6%) with baseline negative scan, follow-up CT after 3–4 days showed bilateral ground glass opacities.

Fig. 3 A 62-year-old man with a history of exposure to a market in Guangzhou, presented with fever and cough for 11 days. **a, b** Non-contrast enhanced chest CT showed multiple ground glass opacification in the both lower lobes and thickening of the adjacent pleura. The interlobular septal thickening in regions of ground glass opacification, representing crazy paving pattern (red arrows)

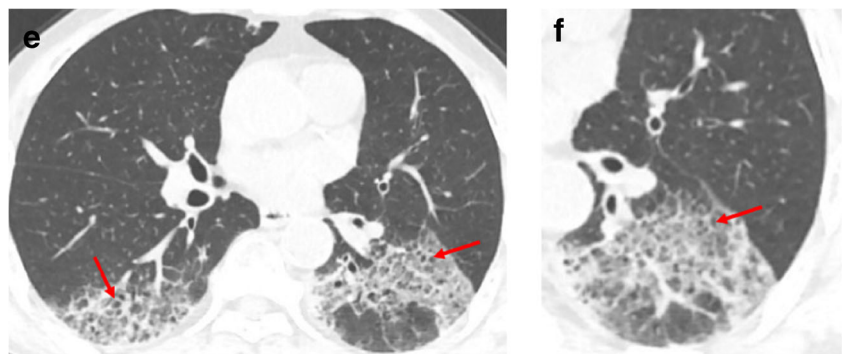

Table 1 Patient characteristics and laboratory results

	Patients (<i>n</i> = 90)
Patient demographics	
Median age, years (range)	50 (18–86)
Men	39 (43%)
Women	51 (57%)
Exposure history	
Exposure to Wuhan or infected patient	86 (96%)
Unknown exposure	4 (4%)
Comorbid conditions	
Any	45 (50%)
Hypertension	17 (19%)
Diabetes	5 (6%)
Cardiovascular disease	3 (3%)
Chronic obstructive pulmonary disease	1 (1%)
Tuberculosis	2 (2%)
Malignancy	2 (2%)
Others	15 (17%)
Signs and symptoms	
Fever	70 (78%)
Cough	57 (63%)
Sputum production	11 (12%)
Fatigue weakness	19 (21%)
Myalgia	25 (28%)
Sore throat	23 (26%)
Chills	6 (7%)
Headache	4 (4%)
Diarrhea	5 (6%)
Nausea	5 (6%)
Vomit	2 (2%)
No obvious symptoms	6 (7%)
Laboratory test	
C-reactive protein (mg/L; normal range 0–10)	
Increased	38 (42%)
Decreased	0 (0%)
Normal	52 (58%)
Leucocytes ($\times 10^9/L$, normal range 3.5–9.5)	
Increased	3 (3%)
Decreased	19 (21%)
Normal	68 (76%)
Positive for (SARS-CoV-2) nucleic acid test by	
Real-time PCR	90 (100%)

Discussion

Considering that the majority of patients had a clear history of exposure in Wuhan or to infected patients, our data confirmed that SARS-CoV-2 has the ability for person-to-person transmission [6, 9, 10].

Infected patients predominantly presented with fever and cough. Notably, some patients (7%) were asymptomatic. These findings indicated that the absence of clinical symptoms cannot rule out the diagnosis of infection. Persons with a clear history of exposure to SARS-CoV-2, regardless of clinical symptoms, should be considered for medical observation, home isolation, and further examination. Similarly, patients with symptoms without a known history of exposure should undergo further examinations.

The numbers of patients infected with SARS-CoV-2 is rapidly increasing nationwide in China. Chest CT can detect lung

Table 2 Imaging findings of patients with SARS-CoV-2 at presentation

	Patients (<i>n</i> = 90)
Distribution	
Periphery distribution	46 (51%)
Bilateral involvement	53 (59%)
Multifocal involvement	62 (69%)
Unifocal involvement	7 (8%)
Number of lobes involved	
0	21 (23%)
1	12 (13%)
2	4 (4%)
3	13 (14%)
4	8 (9%)
5	32 (36%)
More than two lobes involved	53 (59%)
Lobe of lesion distribution	
Left upper lobe	48 (53%)
Left lower lobe	55 (61%)
Right upper lobe	48 (53%)
Right middle lobe	40 (44%)
Right lower lobe	59 (66%)
Bilateral upper lobes	40 (44%)
Bilateral lower lobes	47 (52%)
Patterns of the lesion	
Ground glass opacification	65 (72%)
Consolidation	12 (13%)
Crazy paving pattern	11 (12%)
Cavitation	0 (0%)
Other signs in the lesion	
Interlobular septal thickening	33 (37%)
Linear opacities combined	55 (61%)
Air bronchogram sign	7 (8%)
Other findings	
Adjacent pleura thickening	50 (56%)
Pleural effusion	4 (4%)
Pericardial effusion	1 (1%)
Lymphadenopathy	1 (1%)
Pulmonary emphysema	0 (0%)

Table 3 Image change on repeat chest CT in 52 patients

	Patients (<i>n</i> = 52)
No change	10 (19%)
Disease resolution	4 (8%)
Disease progression	38 (73%)

abnormalities with high sensitivity, which is quite helpful for early diagnosis of the disease that can trigger early treatment, which facilitates the containment of this emergency disease.

Our study showed some common CT imaging features in patients affected by SARS-CoV-2 pneumonia: bilateral, multifocal ground glass opacities, with peripheral distribution. Of note, more than half of the patients had multilobar involvement and lesions were more frequent in the lower lobes. Pleural effusion, pericardial effusion, cavitation, thoracic lymphadenopathy, and pulmonary emphysema were uncommon imaging findings in these patients.

Imaging features of viruses' infections usually appear as multifocal ground glass opacities. A previous study identified that ground glass opacities on CT images correspond to pathological diffuse alveolar damage [11]. Histologically, the opacity of ground glass may be caused by alveoli filled with blood, pus, water, or cells. The CT imaging features of viral pneumonia are associated with the pathogenesis of viral infection. Most viral pneumonia shares similar imaging features in the same Viridae family because of similarities in the pathogenesis [12]. SARS-CoV-2 belongs to the family Coronaviridae, so, as expected, the imaging features of SARS-CoV-2 are similar to SARS-CoV and MERS-CoV infection. Nonetheless, unilateral involvement is more common than multifocal involvement in the early phase of SARS and MERS [13, 14]. In our study, the majority of patients showed multifocal involvement in the initial chest CT scan, and this finding is consistent with a recent report [8]. However, whether this finding is a characteristic feature of the SARS-CoV-2 distinguished from the other two coronaviruses remains to be confirmed by further studies.

The follow-up CT examination in 52 patients showed that 3 patients who had negative baseline scan, rapidly progressed to with bilateral ground glass opacities. Since there is an incubation period after infection with the SARS-CoV-2 [15], a patient may not present any symptoms and imaging abnormalities during this period. At present, real-time PCR is used to confirm SARS-CoV-2 infection from respiratory secretions.

In our study, few patients initially negative for SARS-CoV-2 nucleic acid test had bilateral ground glass opacities in chest CT scans. After a few days, patients converted to positive for SARS-CoV-2 nucleic acid test by real-time PCR. This points out that patient's history, clinical manifestations, imaging characteristics, and laboratory tests are all important elements in the diagnosis of the disease.

Our study had some limitations. First of all, we cannot demonstrate any prognostic role for chest CT, because we did not find any correlation between imaging and the course of the disease. Also, 52 patients with short-term follow-up chest CT showed disease progression. The imaging evaluation of disease progression is not complete, and we will collect more follow-up CT data to observe the evolution and outcome of the disease and provide more imaging information to be correlated with clinical findings.

Conclusion

Chest CT detects minor lung lesions in patients at an early stage of disease, demonstrating its utility in guiding the diagnosis. In a patient with a history of close contact with a SARS-CoV-2-infected patient, early manifestation of bilateral, multifocal, and peripheral ground glass opacities on a chest CT scan might be a sign of a 2019 novel coronavirus infection. Thus, chest CT is suggested as an important tool for SARS-CoV-2 infection diagnosis.

Authors' contributions JL, XT, and LL designed the study; XX was a major contributor in writing the manuscript; CY and JQ collected the imaging and clinical data; LZ, SJ, DH, BC, ZZ, WG, ZL, RJ, TH, YD, LLin, and QG revised it critically for important intellectual content. All authors have read and approved the manuscript.

Compliance with ethical standards

Conflict of interest The authors declare that they have no conflicts of interest.

Ethics approval/consent to participate The study was conducted in accordance with the principles of the Declaration of Helsinki, and Institutional Review Board approval has been obtained. The written informed consent for this retrospective study was waived.

References

1. Richman DD, Whitley RJ, Hayden FG, eds. Clinical virology, 4th edn. Washington: ASM Press; 2016.
2. Su S, Wong G, Shi W, Liu J, Lai ACK, Zhou J, et al. Epidemiology, genetic recombination, and pathogenesis of coronaviruses. *Trends Microbiol.* 2016;24:490–502.
3. Cui J, Li F, Shi ZL. Origin and evolution of pathogenic coronaviruses. *Nat Rev Microbiol.* 2019;17:181–92.
4. Zhu N, Zhang D, Wang W, Li X, Yang B, Song J, et al. A novel coronavirus from patients with pneumonia in China, 2019. *N Engl J Med.* 2020;382:727–33. <https://doi.org/10.1056/NEJMoa2001017>.
5. Huang C, Wang Y, Li X, Ren L, Zhao J, Hu Y, et al. Clinical features of patients infected with 2019 novel coronavirus in Wuhan, China. *Lancet.* 2020;395:497–506. [https://doi.org/10.1016/S0140-6736\(20\)30183-5](https://doi.org/10.1016/S0140-6736(20)30183-5).
6. Chan JF, Yuan S, Kok KH, To KK, Chu H, Yang J, et al. A familial cluster of pneumonia associated with the 2019 novel coronavirus indicating person-to-person transmission: a study of a family

- cluster. *Lancet*. 2020;395:514–23. [https://doi.org/10.1016/S0140-6736\(20\)30154-9](https://doi.org/10.1016/S0140-6736(20)30154-9).
7. Hansell DM, Bankier AA, MacMahon H, McLoud TC, Müller NL, Remy J. Fleischner Society: glossary of terms for thoracic imaging. *Radiology*. 2008;246:697–722.
 8. Chung M, Bernheim A, Mei X, Zhang N, Huang M, Zeng X, et al. CT imaging features of 2019 novel coronavirus (2019-nCoV). *Radiology*. 2020. <https://doi.org/10.1148/radiol.2020200230>.
 9. Chen N, Zhou M, Dong X, Qu J, Gong F, Han Y, et al. Epidemiological and clinical characteristics of 99 cases of 2019 novel coronavirus pneumonia in Wuhan, China: a descriptive study. *Lancet*. 2020;395:507–13. [https://doi.org/10.1016/S0140-6736\(20\)30211-7](https://doi.org/10.1016/S0140-6736(20)30211-7).
 10. Xu X, Chen P, Wang J, Feng J, Zhou H, Li X, et al. Evolution of the novel coronavirus from the ongoing Wuhan outbreak and modeling of its spike protein for the risk of human transmission. *Sci China Life Sci*. 2020. <https://doi.org/10.1007/s11427-020-1637-5>.
 11. Chong S, Kim TS, Cho EY. Herpes simplex virus pneumonia: high-resolution CT findings. *Br J Radiol*. 2010;83:585–9.
 12. Koo HJ, Lim S, Choe J, Choi SH, Sung H, Do KH. Radiographic and CT features of viral pneumonia. *Radiographics*. 2018;38:719–39.
 13. Ooi GC, Daqing M. SARS: radiological features. *Respirology*. 2003;8(Suppl):S15–9.
 14. Das KM, Lee EY, Langer RD, Larsson SG. Middle East respiratory syndrome coronavirus: what does a radiologist need to know? *AJR Am J Roentgenol*. 2016;206:1193–201.
 15. Heymann DL. Data sharing and outbreaks: best practice exemplified. *Lancet*. 2020;395:469–70. [https://doi.org/10.1016/S0140-6736\(20\)30184-7](https://doi.org/10.1016/S0140-6736(20)30184-7).

Publisher's note Springer Nature remains neutral with regard to jurisdictional claims in published maps and institutional affiliations.